Atopic Dermatitis

A Visual Guide to Diagnosis Severity

Document finalize/revise: 08.2020 Owner: R. Flynn, CPNP-PC



Mild Atopic Dermatitis

Localized mild eczematous plaques

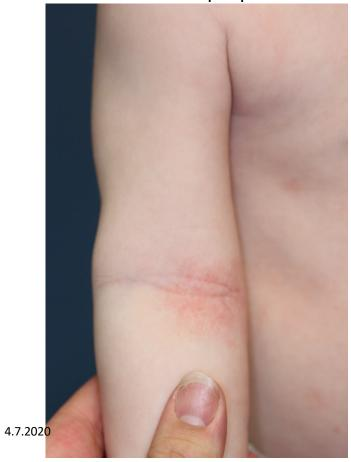

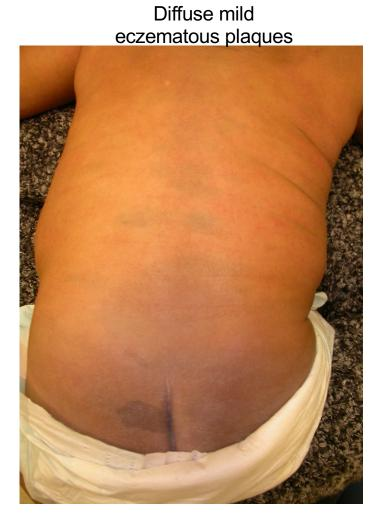

2

Mild-Moderate Atopic Dermatitis

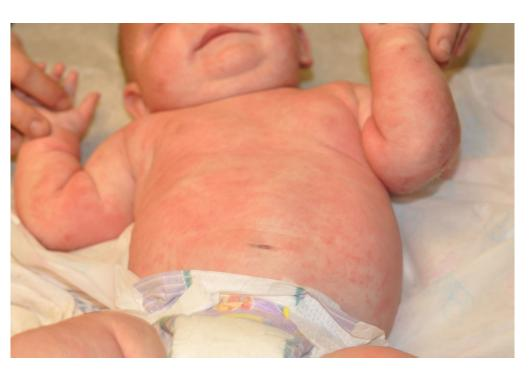

Diffuse mild-moderate eczematous plaques

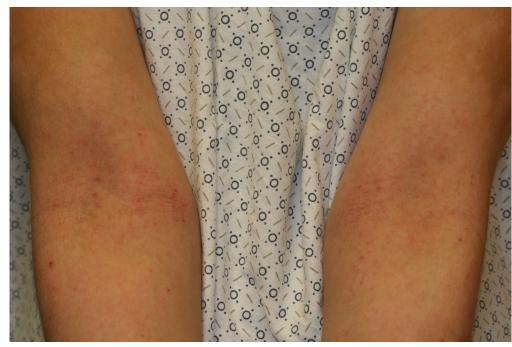

Localized mild-moderate eczematous plaques with lichenification and excoriations

Moderate Atopic Dermatitis

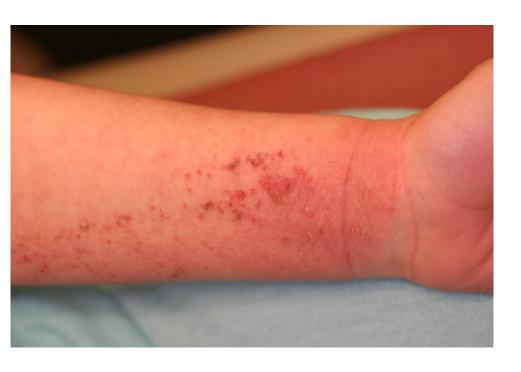

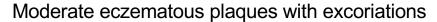

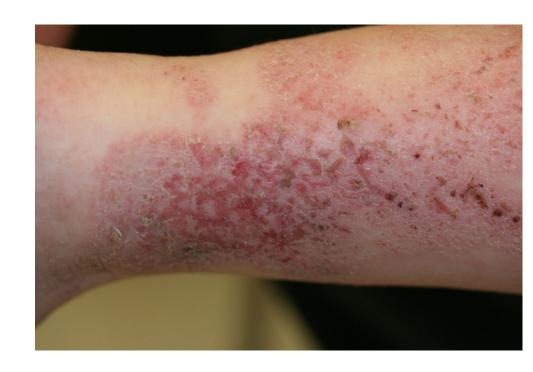

Moderate eczematous plaques with excoriations

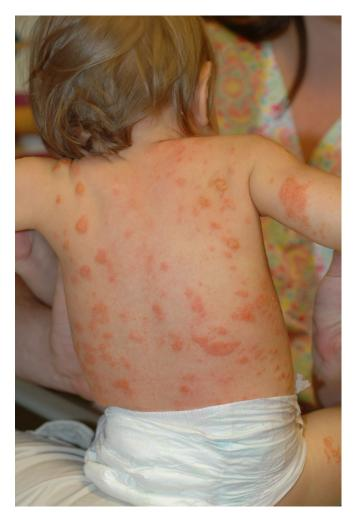

Widespread nummular eczematous plaques

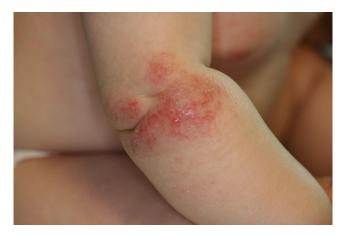

Localized eczematous plaque with edema and erosions

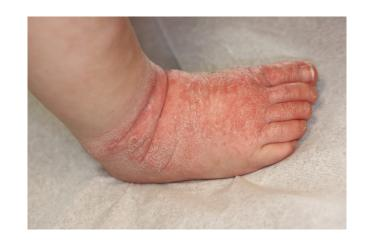

Localized moderate eczematous plaque with lichenification

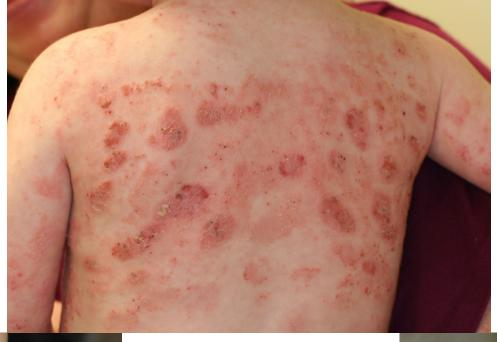

Widespread nummular eczematous plaques

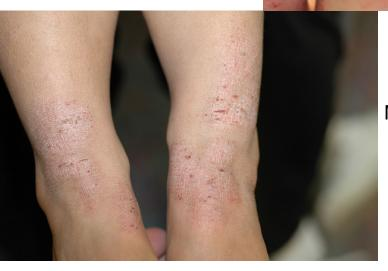

Moderate eczematous plaques with lichenification and excoriations

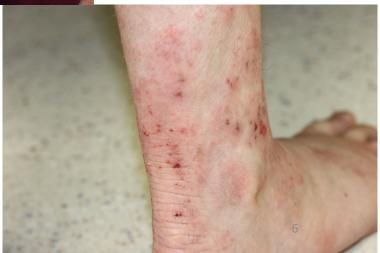

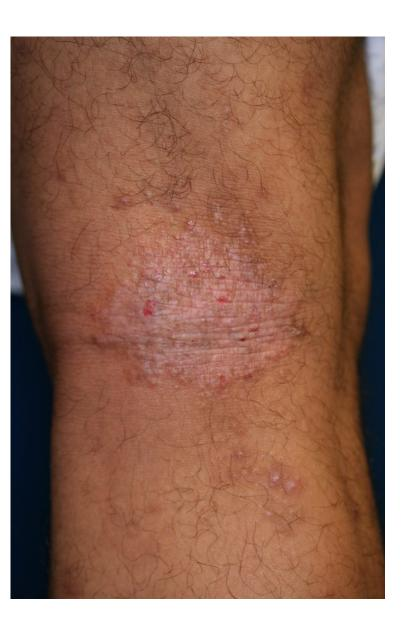

Localized lichenified eczematous plaques

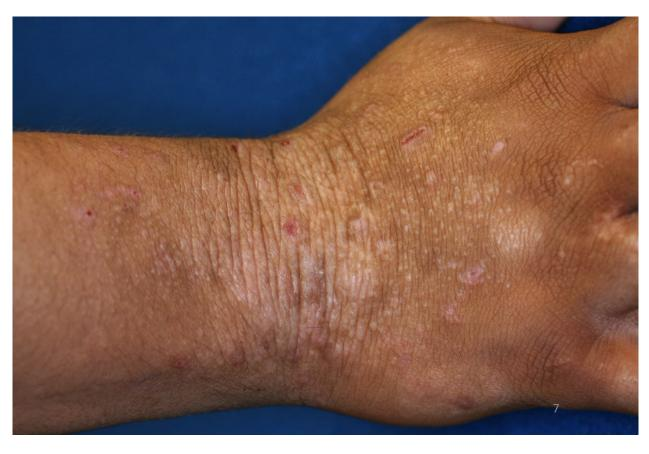

Moderate - Severe Atopic Dermatitis

Moderate diffuse eczematous plaques with excoriations

Moderate nummular eczematous plaques

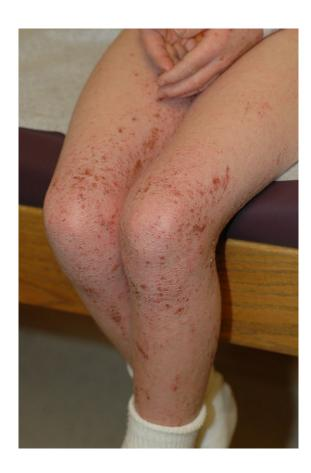

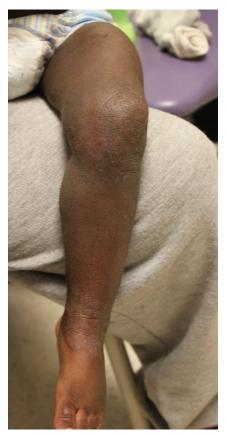

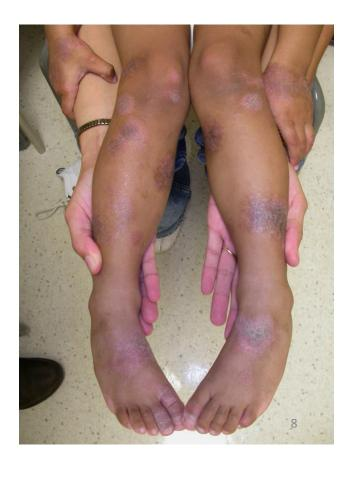

Diffuse erythema with widespread eczematous plaques Lichenified plaques on knees with diffuse erosions on popliteal fossae

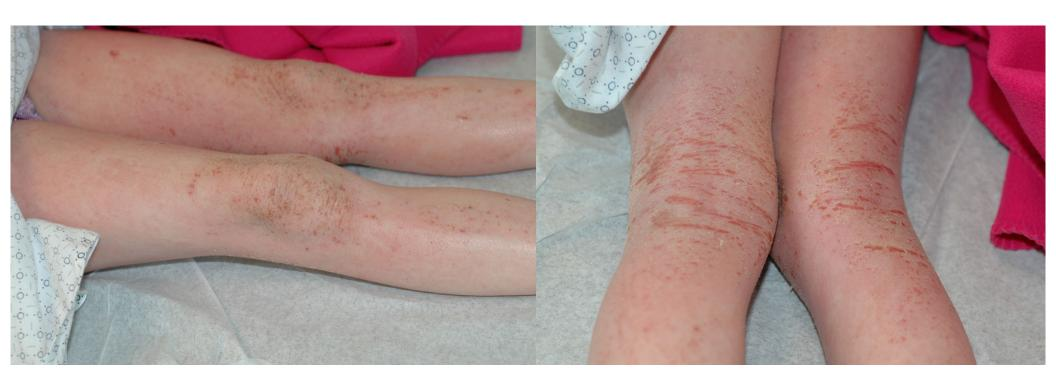

Severe Atopic Dermatitis

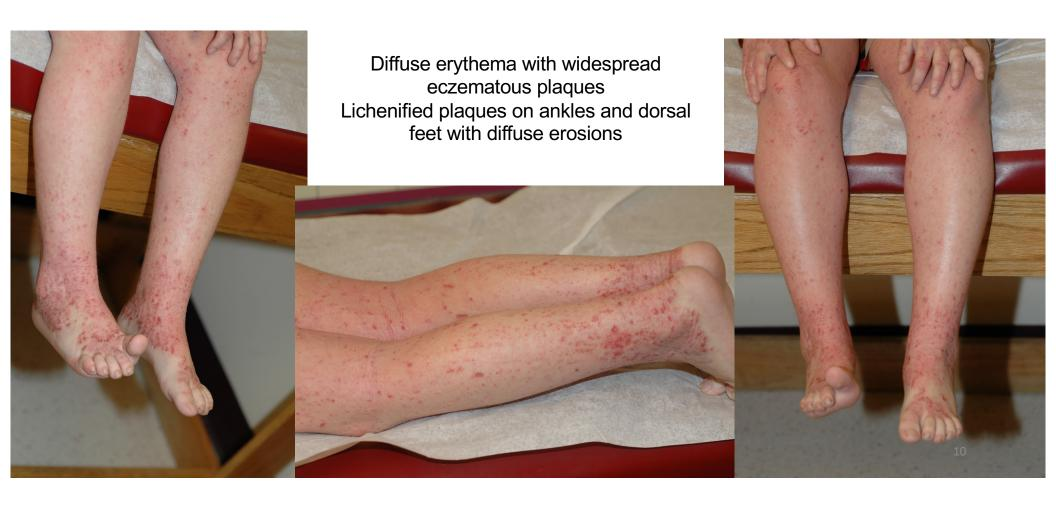

Diffuse eczematous plaques with extensive erosions involving extremities Possible secondary infection involving antecubital fossae

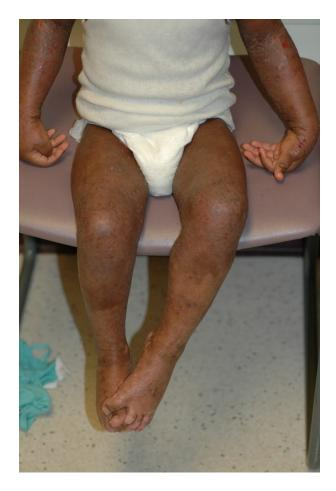

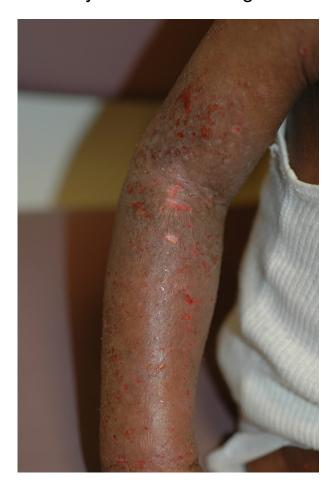

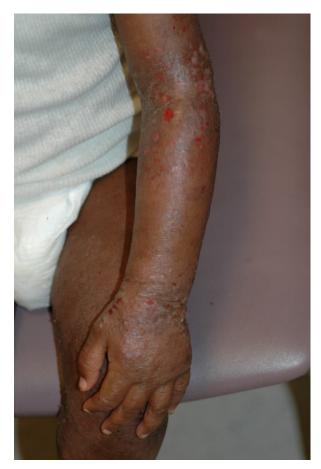

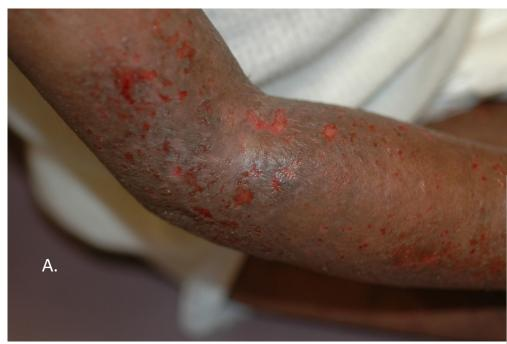

A. Diffuse eczematous plaques with extensive erosions Possible secondary infection

B. Thick nummular eczematous plaques with extensive erosions Possible secondary infection

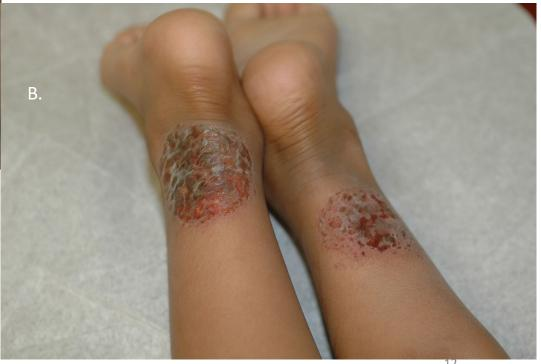

12